

Research Article

Diverse Expression of IL-32 in Diffuse and Intestinal Types of Gastric Cancer

Mladen Pavlovic,¹ Nevena Gajovic,² Milena Jurisevic,³ Slobodanka Mitrovic,⁴ Gordana Radosavljevic,² Jelena Pantic,² Nebojsa Arsenijevic,² and Ivan Jovanovic,⁹

¹Department of Surgery, Faculty of Medical Sciences, University of Kragujevac, Serbia

²Center for Molecular Medicine and Stem Cell Research, Faculty of Medical Sciences, University of Kragujevac, Serbia ³Department of Pharmacy, Faculty of Medical Sciences, University of Kragujevac, Serbia

⁴Department of Pathology, Faculty of Medical Sciences, University of Kragujevac, Serbia

Correspondence should be addressed to Nevena Gajovic; gajovicnevena@yahoo.com

Received 23 July 2018; Accepted 12 September 2018; Published 4 October 2018

Academic Editor: Mitsuro Kanda

Copyright © 2018 Mladen Pavlovic et al. This is an open access article distributed under the Creative Commons Attribution License, which permits unrestricted use, distribution, and reproduction in any medium, provided the original work is properly cited.

Introduction. Gastric cancer (GC) represents one of the most common cancers worldwide, frequently diagnosed at advanced stages with poor prognosis, indicating on need for new diagnostic and prognostic markers. The aim of the study was to determine the expression of IL-32, proinflammatory and angiogenic mediators, in patients with diffuse and intestinal gastric cancer and the relationship with clinicopathological aspects. *Material and Methods*. The tissue samples of diffuse and intestinal types of tumor of 70 patients with gastric cancer were analyzed. Expression of IL-32, VEGF, IL-17, and CD31 was measured by immunohistochemistry. *Results*. IL-32 expression was significantly lower in tissue samples from patients with diffuse type of gastric cancer that is also a severe and more progressive form (TNM stages III and IV, poor histological differentiation, and higher nuclear grade III). Expression of IL-17 was also decreased in patients with diffuse type of gastric cancer. Microvascular density was diminished in diffuse type of gastric cancer. *Conclusions*. Downregulated expression of IL-32 in tumor tissue of patients with diffuse type of gastric cancer may implicate on its role in limiting ongoing proinflammatory and proangiogenic processes. This emphasizes on unrecognized role of IL-32 in biology of diffuse type of gastric cancer.

1. Introduction

Gastric cancer is the fourth most common type of cancer and the second cause of cancer-related deaths after lung cancer [1, 2]. The various incidence of gastric cancer among population is considered to be mainly associated with variations in diet [3, 4]. The poor prognosis of this type of tumor is mainly because of late diagnosis and because the early stages do not give any clinical manifestations.

One of the most widely used histological classification of gastric cancer is based on Lauren's criteria, in which gastric adenocarcinoma is a heterogeneous disease histologically divided into intestinal, diffuse, mixed, and indeterminate subtypes [4, 5] and can be anatomically classified as proximal or distal type of tumor [2, 6]. These two types of tumors differ in morphology, epidemiology, progression pattern, genetic basis, and clinical manifestations. Intestinal tumor cells are often adhesive metastatic cells that usually form tubular or glandular structures [1, 7, 8]. Intestinal type of gastric cancer spreads via lymphatic or vascular vessels, and the lesions are irregularly straggled. Diffuse gastric cancer consists of nonadhesive cells that predominantly infiltrate stroma, that is not characteristic of intestinal form. The fact that diffuse type of gastric cancer mainly invades peritoneum cavity is one of the main reasons for shorter duration of disease and poor prognosis [7, 9, 10].

Inflammation and angiogenesis are important factors for carcinogenesis that have big impact on progression and invasion of tumor cells [11–13]. Numerous investigations have revealed various molecular and cellular pathways that are vital for linking inflammation and cancer [13–15]. The effect of immune cells on tumor cells partly depends on the

production of cytokines, chemokines, growth factors, and reactive oxygen species [16].

One of the most intriguing among numerous cytokines that has role in both hallmarks of cancer is recently described interleukin 32. IL-32 induces the production of proinflammatory cytokines and also directly affects the development and maturation of specific immune cells [17, 18]. IL-32 is also involved in numerous inflammatory and infectious diseases, including rheumatoid arthritis, chronic obstructive pulmonary disease, mycobacterium tuberculosis infections, and inflammatory bowel disease [19-23]. Regarding the role of this cytokine in tumor biology, it is diverse and opposite. This is mainly due to different isoforms that are located in tumor tissue. Expression of this cytokine in tumor tissue is, in most cases, higher than that in peritumoral or normal tissue and has a prognostic significance; the higher expression usually is strongly correlated with worse prognosis and more progressive form of disease [24, 25]. Some literature data showed antitumorigenic effect of this cytokine [26]. Its role in tumor angiogenesis is still controversial and less defined.

There are almost no data about the role and expression pattern of this cytokine in different histological forms of gastric cancer and intestinal and diffuse type of gastric cancer. The aim of this study is to reveal some data about expression and possible role in gastric carcinogenesis, especially in these two tumor types: diffuse and intestinal gastric cancer.

2. Material and Methods

2.1. Ethic Approvals. The study was conducted at the Center for Abdominal Surgery, Center for Pathology, Clinical Center of Kragujevac, and Center for Molecular Medicine and Stem Cell Research, Faculty of Medical Sciences, University of Kragujevac, Serbia. All patients gave their informed consent. Ethical approvals were obtained from relevant Ethics Committees of the Clinical Center of Kragujevac, Kragujevac, Serbia, and Faculty of Medical Sciences, University of Kragujevac, Serbia (number 01-11478). All research procedures were made according to the *Principles of Good Clinical Practice* and the Declaration of Helsinki.

2.2. Patients. The study included 70 patients with gastric cancer. The diagnosis of gastric cancer was based on gastroscopic and histopathological criteria. The study excludes patients with no well-defined pathology, inadequate clinical document, or with previously diagnosed gastric cancer who were treated with radiation and chemotherapy. In the present study, we analyzed clinical data about age, gender, pathologic reports (nuclear grade and well/moderate/poor differentiation), and clinical stage by TNM (tumor, nodes, and metastasis) of patients with gastric cancer. Welldifferentiated and moderately differentiated tumors (well/ moderate) were defined as low-grade lesions, whereas poorly differentiated tumors (poor) were defined as high-grade lesions according to the WHO guidelines [27]. Grading was based on the evaluation of the worst area, excluding areas of focal dedifferentiation present at the invasive margin of the tumor [28]. Poorly differentiated tumors have repeatedly been shown to behave more aggressively than

well-/moderately differentiated carcinomas in multivariate analysis [28]. The classification of nuclear grade of tumor tissue (I+II and III+IV) was based on the evaluation of the size and shape of the nucleus in tumor cells and the percentage of tumor cells that are in the process of dividing or growing [29].

2.3. Immunohistochemical Staining of VEGF, IL-32, IL-17, and CD31. Paraffin-embedded samples were consecutively cut to a thickness of 4–5 μ m. Each section was deparaffinized and rehydrated with graded ethanol. Antigen retrieval was performed by microwave heating for 20 minutes in 10 mM sodium citrate buffer (pH 6.0). Activity of endogenous peroxidase was blocked with a 3% hydrogen peroxide solution for 10 min at room temperature. After washing with PBS, slides were incubated with mono/polyclonal antibodies against VEGF (ab16883, Abcam, Cambridge, UK, at a 1:200 dilution), IL-32 (ab37158, Abcam, Cambridge, UK, at 10 µg/ml), IL-17 (ab79056, Abcam, Cambridge, UK, at a 1:100 dilution), and CD31 (ab79056, Abcam, Cambridge, UK, at a 1:200 dilution) for 60 min in a humid chamber, respectively. Sections were washed in PBS three times and then incubated with antirabbit/mouse secondary antibody, respectively, for 15 min at room temperature. Immunostaining was performed using the Envision system with diaminobenzidine (DakoCytomation, Glostrup, Denmark). Finally, the signal was developed with 3,3-diaminobenzidine tetrahydrochloride (DAB), and all of the slides were counterstained with hematoxylin. Negative controls were treated in the same way with the primary antibodies omitted. Positive controls consisted of tissue known to contain the protein of interest [30]. An Olympus microscope (BX50 model) equipped with a digital camera was used to prepare microphotographs with magnifications of 200x or 400x.

2.4. *IHC Scoring*. Two independent pathologists investigated all tissue specimens. The tissue samples were analyzed using semiquantitative modified scoring system, according to the percentage of tumor tissue stained with IL-32 and intensity of staining [25, 31]. The IHC score was calculated by addition of the percentage of positively stained cells to the staining intensity. The percentage of positive cells ranged between 0 and 3, i.e., 0, if less than 10% of tumor cells were stained; 1, if 10–25% of tumor cells were stained; 2, if 25–50% were positive; and 3, if >50% were positive. The staining intensity was scored as 0 for negative, 1 for weak, 2 for moderate, and 3 for strong intensity. The IHC score was ranged between 0 and 6.

VEGF scoring was calculated according to the presence, intensity, and percent of positive cells, as previously described [30, 31]. Brown or brown-yellow staining in the cell membrane or cytoplasm was considered as positive. The negative controls were unstained. The number of positive cells in 500 tumor cells was counted within 3 randomly selected high-power fields (\times 400). Four grades were defined according to the percentage of positively stained cells: 0, no immunopositive cells; 1, <25% immunopositive cells; 2, 25–50% immunopositive cells; 3, >50% immunopositive cells. Four grades were defined according to color-staining

	Gastric cancer		
	Intestinal type $(n = 50)$	Diffuse type $(n = 20)$	Р
Gender (male/female)	41/9	8/12	0.025
Age (mean (range))	75.07 (54–92)	65.20 (55–79)	0.005
TNM classification (I and II/III and IV)	30/20	6/14	0.045
Nuclear grade (I/II/III)	4/35/11	0/0/20	0.001
Histological differentiation rate (well/moderate/poor)	11/26/13	0/0/20	0.001
Blood vessel invasion (absent/present)	37/13	8/12	0.011

TABLE 1: Baseline characteristics of patients with intestinal and diffuse type of GC.

intensity: 0, no color; 1, weak, pale yellow; 2, medium brown; 3, strong, dark brown.

Two independent pathologists considered CD-31positive single endothelial cells or CD-31-positive clusters of endothelial cells as a microvessel. At first, slides were examined at an original magnification of 40x. Three "hot spots" (areas with the highest microvessel density) from each slide were identified and these are as were photographed by a digital camera at an original magnification of 200x. The area of this histological field was 0.704 μ m. MVD (microvessel/ HPF) and the number of microvessels evaluated according to Weidner et al. (1991). MVD of the specimen was estimated as a mean of MVD in three histological fields.

Expression of IL-17 was localized in the cytoplasm of mononuclear cells. Light microscopic analysis was performed by manually counting positively stained cells in 3 separate areas of intratumoral regions under 400x high-power magnifications [32].

2.5. Statistical Analysis. The data were analyzed using the commercially available SPSS 20.0 software. The results were reported as mean and standard error of mean (SEM). Results were analyzed using the Student's *t*-test for independent samples if the data had normal distribution or Mann–Whitney *U* test for data without normal distribution. Spearman's correlation assessed the possible relationship between the IL-32 expression and histological form of gastric cancer. Strength of correlation was defined as negative or positive weak (-0.3 to -0.1 or 0.1 to 0.3), moderate (-0.5 to -0.3 or 0.3 to 0.5), or strong (-1.0 to -0.5 or 1.0 to 0.5). Statistical significance was set at p < 0.05.

3. Results

Seventy patients with gastric cancer were enrolled in this study. Clinical and pathologic characteristics of these patients are presented in Table 1. Patients with gastric cancer were divided in two groups on the basis of type of tumor: diffuse form and intestinal form of gastric cancer. Significant difference was observed in gender distribution (p = 0.025). Histopathological analysis confirmed that 12 female patients had diagnosed diffuse type of gastric cancer (41 males and 8 females). Moreover, significant difference was observed in age between patients with diffuse (mean age 65.2 ± 2.72) and intestinal type of gastric cancer (mean age 75.07 ± 1.13). Patients with diagnosed intestinal form of gastric cancer were

significantly greater (p = 0.005) in comparison to patients with diffuse form of tumor (Table 1).

3.1. More Severe and Aggressive Disease Associated to Diffuse Form of Tumor. Patients with different forms of gastric cancer were divided into two categories on the basis of TNM stage of disease: I+II and III+IV. As shown in Table 1, patients with diffuse form of tumor appear to have an advanced TNM stage of disease (TNM stage III+IV) (p = 0.045), while patients with intestinal form of gastric cancer mostly had localized tumor (TNM stage I+II).

Patients with diffuse form of gastric cancer appeared to have higher nuclear grade (p = 0.001), while patients with intestinal form of gastric cancer mostly had lower nuclear grade (Table 1).

Further, we analyzed patients with different forms of gastric cancer, according to histological differentiation rate: well/moderate and poor. Majority of patients with diffuse form of cancer had poor tumor tissue differentiation (p = 0.001), while patients with intestinal form of gastric cancer had mostly better tumor tissue differentiation (Table 1). According to results from Table 1, TNM classification and nuclear and histological grade suggested that patients with diffuse type of gastric cancer have more severe form of disease compared to patients with intestinal form of tumor.

3.2. Lower Expression of IL-32 Associated to Diffuse Form of Gastric Cancer. The results have shown that majority of patients with diffuse type of gastric cancer had score 4 or less, while most of the patients with intestinal form of tumor had score 4 or higher (p = 0.001; Figure 1(a), right panel). Within patients with diffuse type of gastric cancer, IL-32 score 2 was recorded for 40% of patients, while IL-32 score 2 was recorded for 3% of patients with intestinal type of gastric cancer (Figure 1(a), left panel). Moreover, Spearman's correlation test revealed that higher expression of IL-32 negatively correlates with more severe diffuse form of gastric cancer (r = -0.367; p = 0.002).

3.3. Lower Microvascular Density and IL-17 Expression in Diffuse Form of Gastric Cancer. Immunohistochemistry results have shown that patients with diffuse form of tumor have significantly lower MVD in comparison to patients with intestinal type of gastric cancer (p = 0.009), suggesting on dramatically less level of angiogenesis in diffuse form of gastric cancer (Figure 2(a)).

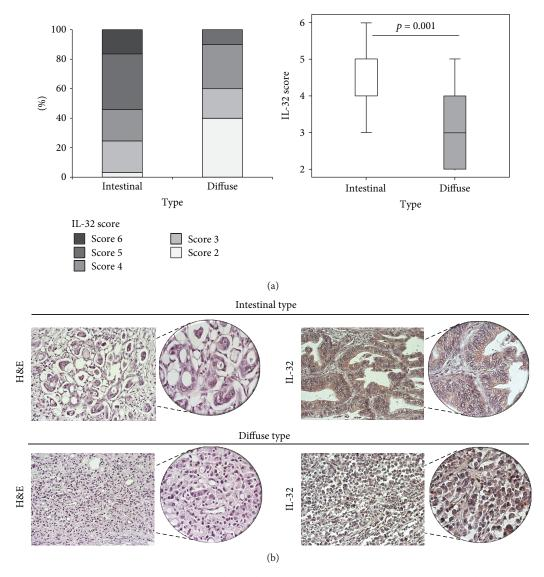

FIGURE 1: IL-32 score in patients with intestinal and diffuse form of gastric cancer. (a) Patients with diffuse type of cancer had IL-32 score 4 or less, while patients with intestinal type had IL-32 score 4 or higher. Significantly lower IL-32 score in patients with diffuse type in comparison to patients with intestinal type of gastric cancer (p = 0.001). p values were assessed by Student's unpaired *t*-test. (b). H&E staining of representative tumor tissue of intestinal and diffuse type of gastric cancer. Representative IL-32 staining in patients with intestinal and diffuse type of gastric cancer (200 and 400x magnification).

There was no statistical difference in VEGF expression between patients with diffuse and intestinal type of gastric cancer (Figure 3(b)). Analyses of IL-17 expression have revealed that patients with diffuse form of gastric cancer had significantly lower expression of this cytokine in comparison to patients with intestinal tumor form (p = 0.029; Figure 3(a)).

4. Discussion

Gastric cancer is one of the most frequently diagnosed malignancies and the second cause of cancer-related death in population [2]. According to Lauren's classification as well as the World Health Organization, there are two major histological entities of gastric cancer: intestinal and diffuse type [33, 34]. *Helicobacter pylori* infection; *Helicobacter* pylori-associated chronic gastritis, atrophy, and intestinal metaplasia; lifestyle; and diet are the main risk factors for the development of intestinal type of gastric cancer [35, 36]. On the contrary, diffuse type of this tumor is more frequently linked to with genetic mutations [2]. Intestinal type of gastric cancer consists of tubular or glandular metaplastic cell formations, while poorly differentiated diffuse form of tumor is usually formed of cells without gland formation, with the presence of signet ring cells and mucin [37, 38]. Our results have shown that diffuse form of cancer dominated in younger female patients while intestinal form of gastric cancer was more frequent in elder male patients (Table 1). Moreover, TNM classification, nuclear grade, and histological score clearly suggested that diffuse form of cancer is more severe than intestinal form (Table 1). These results are in line with previous reports

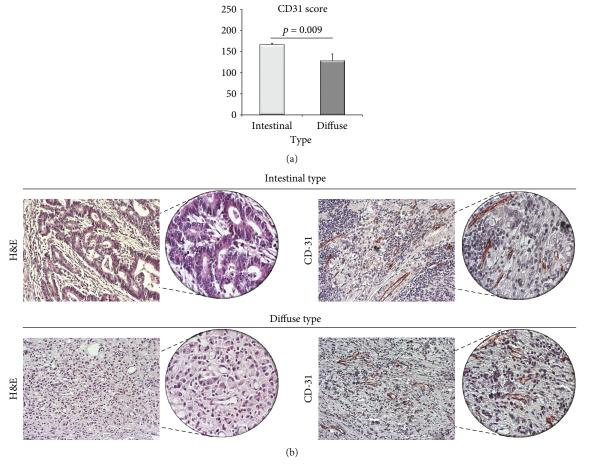

FIGURE 2: Microvascular density of intestinal and diffuse form of gastric cancer. (a) MVD was significantly lower in patients with diffuse form compared to patients with intestinal form of gastric cancer (p = 0.009). p values were assessed by Mann–Whitney rank sum test. (b) H&E staining of representative tumor tissue of intestinal and diffuse type of gastric cancer. Representative sections demonstrate MVD in tumor tissue of patients with intestinal and diffuse type of gastric cancer (200 and 400x magnification).

claiming that intestinal gastric cancer most commonly occurs in elderly male patients and exhibits a longer course and better prognosis, while diffuse form is often associated with younger age, predominantly in younger women with worse prognosis [9, 38].

In order to investigate potential biological role of IL-32 in obvious difference in severeness of diffuse form of gastric cancer in comparison to intestinal form, we have analyzed the expression of IL-32 in tumor tissue. Our results revealed higher IL-32 expression in patients with diffuse type of gastric cancer in comparison to intestinal form of tumor. It has been reported that systemic concentration of IL-32 is significantly increased in patients with gastric cancer in comparison to healthy control [24]. Ishigami et al. have shown that tumor depth and lymph node metastases as well as lymphatic and venous invasion developed more frequently in IL-32-positive gastric cancer [39]. Earlier study also confirmed that expression of IL-32 in patients with gastric cancer positively correlated with poor prognosis. Moreover, IL-32 by promoting production of MMP2, MMP9, IL-8, and VEGF facilitates invasion as well as migration of tumor cells [40]. Interestingly, all the data refer to intestinal type of gastric cancer.

The degree of microvascular density in tumor is nowadays assessed by CD31 protein expression. Platelet/endothelial cell adhesion molecule-1 (PECAM-1) or CD31 is a multifunctional molecule involved in different processes like platelet biology, signal transduction, transendothelial migration of leukocytes, and inflammation as well as endothelial cell biology [41]. Moreover, CD31 plays an important role in tumor biology in few ways. It is one of the most abundant junctions set deep between endothelial cells, thus supporting the integrity of endothelial membrane and regulating leukocyte migration and vascular permeability [41, 42]. Our results have revealed that diffuse form of gastric cancer had significantly lower MVD in comparison to intestinal form of tumor. Previous reports have suggested that intestinal form of gastric cancer spreads predominantly in the liver via direct hematogenous way, while diffuse gastric cancer is more invasive and gives metastatic lesions directly in peritoneal cavity. The reason for this different way of spreading tumors is the fact that intestinal form is more dependent on angiogenesis in comparison to diffuse form of tumor [43]. In line with the previous findings are our results suggesting that decreased MVD reflects less degree of angiogenesis in diffuse form in comparison to intestinal form of gastric cancer.

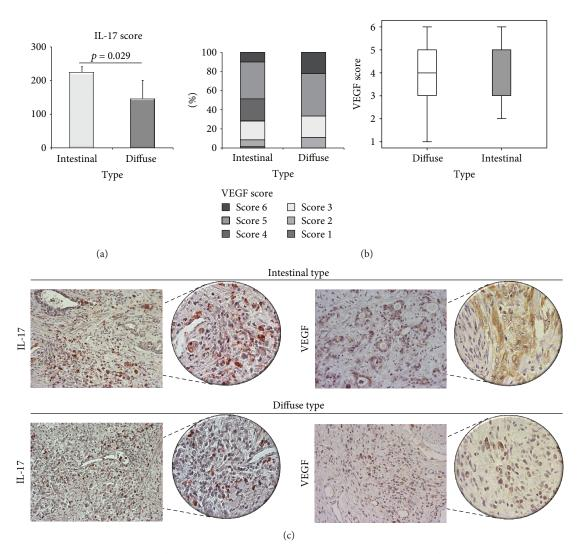

FIGURE 3: Immunohistochemical analysis of IL-17 and VEGF in patients with intestinal and diffuse form of gastric cancer. (a) Significantly lower IL-17 score in patients with diffuse type in comparison to patients with intestinal type of gastric cancer (p = 0.029). (b) No statistical significance in VEGF score between patients with diffuse form and intestinal form of gastric cancer (p > 0.05). p values were assessed by Mann–Whitney rank sum test. (c) Representative IL-17 and VEGF staining in tumor tissue of patients with intestinal and diffuse type of gastric cancer (200 and 400x magnification).

As the reason for this significant difference in microvascular density can be the presence or absence of different pro-/antiangiogenic markers, in the continuation of our research, we have focused on analyzing expression of these factors in diffuse and intestinal form of gastric cancer. First, we have analyzed expression of vascular endothelial growth factor (VEGF), which is one of the most potent proangiogenic factors. VEGF is an endothelial cell-specific mitogen which is important for endothelial cell survival, proliferation, and migration [44, 45]. The main sources of this factor are various cell types such as tumor cells, macrophages, or platelets [46]. Abundant expression of VEGF has an important role in the pathogenesis of cancer, proliferation of tumor cells, and the development of metastatic lesions [47, 48]. However, we have not found significant difference between expression of VEGF in diffuse and intestinal form of gastric cancer. This result suggests that difference in microvascular density between diffuse and intestinal type of gastric cancer is not caused by VEGF.

IL-17 is a cytokine produced mainly by Th17 cells, although other types of cells such as $\gamma\delta$ T lymphocytes and type 3 innate lymphoid cells can also be important sources of this cytokine [49]. Previous reports suggested that IL-17 is abundantly expressed in different forms of tumors and that its concentration positively correlates with VEGF expression in tumors [50]. Moreover, Iida et al. have shown that patients whose infiltrates in gastric cancers had increased number of Th17 cells with increased expression of IL-17 and IL-23 mRNA had more invasive form of tumors [32]. Our analyses of IL-17 expression in gastric cancer have showed that patients with diffuse form of tumor had significantly lower expression of this cytokine compared to patients with intestinal form of the tumor (Figure 3(a)). This result is in line with previous studies suggesting that IL-17 has an important role as a proangiogenic factor [51]. Moreover, significant lower

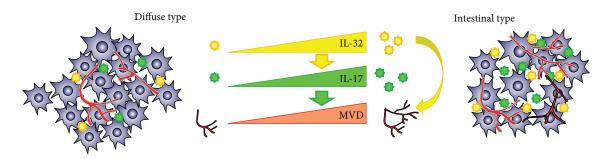

FIGURE 4: Schematic diagram describing mechanism responsible for IL-32-mediated suppression of angiogenesis in diffuse type of gastric cancer. IL-32 directly and indirectly, through the suppression of IL-17, reduces angiogenesis and subsequent microvascular density, which in turn attenuates hematogenous metastasis of diffuse type of gastric cancer.

expression of IL-17 and no detectable difference in VEGF expression suggest that diminished IL-17 may cause reduce angiogenesis and subsequent milder microvascular density in diffuse type of gastric cancer.

According to the presented data, it appears that decreased expression of IL-32 may inhibit production of proinflammatory and proangiogenic factor IL-17 and thus suppresses formation of new blood vessels which in turn results in diminished hematogenous metastatic potential of diffuse form of cancer (Figure 4).

5. Conclusions

In summary, decreased local presence of IL-32, reflected through a lower expression, in diffuse type of gastric cancer patients, with a higher nuclear grade, poor tumor tissue differentiation, and advanced TNM stage of disease, may be considered as a sign of the tumor's malignant progression and, consequently, of a poor prognosis for patients. This finding throws a new light on the role of IL-32 in biology of diffuse form of gastric cancer.

Data Availability

All data used to support the findings of this study are included within the article.

Conflicts of Interest

The authors declare that they have no conflict of interests.

Acknowledgments

The authors thank Aleksandar Ilic for the excellent technical assistance. This work was supported by grants from the Serbian Ministry of Science and Technological Development (175071 and 175069), Serbia, and from the Faculty of Medical Sciences, University of Kragujevac (Project JP 15/16), Serbia.

References

- Y. C. Chen, W. L. Fang, R. F. Wang et al., "Clinicopathological variation of Lauren classification in gastric cancer," *Pathology* and Oncology Research, vol. 22, no. 1, pp. 197–202, 2016.
- [2] B. Hu, N. El Hajj, S. Sittler, N. Lammert, R. Barnes, and A. Meloni-Ehrig, "Gastric cancer: classification, histology and

application of molecular pathology," *Journal of Gastrointesti*nal Oncology, vol. 3, no. 3, pp. 251–261, 2012.

- [3] S. Liu, F. Feng, G. Xu et al., "Clinicopathological features and prognosis of gastric cancer in young patients," *BMC Cancer*, vol. 16, no. 1, p. 478, 2016.
- [4] J. H. Pyo, S. Ahn, H. Lee et al., "Clinicopathological features and prognosis of mixed-type T1a gastric cancer based on Lauren's classification," *Annals of Surgical Oncology*, vol. 23, no. S5, pp. 784–791, 2016.
- [5] F. Berlth, E. Bollschweiler, U. Drebber, A. H. Hoelscher, and S. Moenig, "Pathohistological classification systems in gastric cancer: diagnostic relevance and prognostic value," *World Journal of Gastroenterology*, vol. 20, no. 19, pp. 5679–5684, 2014.
- [6] J. Shi, Y. Qu, and P. Hou, "Pathogenetic mechanisms in gastric cancer," World Journal of Gastroenterology, vol. 20, no. 38, pp. 13804–13819, 2014.
- [7] S. Susman, R. Barnoud, F. Bibeau et al., "The Lauren classification highlights the role of epithelial-to-mesenchymal transition in gastric carcinogenesis: an immunohistochemistry study of the STAT3 and adhesion molecules expression," *Journal of Gastrointestinal and Liver Diseases*, vol. 24, no. 1, pp. 77–83, 2015.
- [8] L. J. Xiao, E. H. Zhao, S. Zhao et al., "Paxillin expression is closely linked to the pathogenesis, progression and prognosis of gastric carcinomas," *Oncology Letters*, vol. 7, no. 1, pp. 189–194, 2014.
- [9] M. Z. Qiu, M. Y. Cai, D. S. Zhang et al., "Clinicopathological characteristics and prognostic analysis of Lauren classification in gastric adenocarcinoma in China," *Journal of Translational Medicine*, vol. 11, no. 1, p. 58, 2013.
- [10] M. Cislo, A. A. Filip, G. J. Arnold Offerhaus et al., "Distinct molecular subtypes of gastric cancer: from Laurén to molecular pathology," *Oncotarget*, vol. 9, no. 27, pp. 19427–19442, 2018.
- [11] W. Lin and M. Karin, "A cytokine-mediated link between innate immunity, inflammation, and cancer," *The Journal* of *Clinical Investigation*, vol. 117, no. 5, pp. 1175–1183, 2007.
- [12] G. Landskron, M. De La Fuente, P. Thuwajit, C. Thuwajit, and M. A. Hermoso, "Chronic inflammation and cytokines in the tumor microenvironment," *Journal of Immunology Research*, vol. 2014, Article ID 149185, 19 pages, 2014.
- [13] D. W. Beury, K. H. Parker, M. Nyandjo, P. Sinha, K. A. Carter, and S. Ostrand-Rosenberg, "Cross-talk among myeloidderived suppressor cells, macrophages, and tumor cells impacts the inflammatory milieu of solid tumors," *Journal of Leukocyte Biology*, vol. 96, no. 6, pp. 1109–1118, 2014.

- [15] S. E. Erdman and T. Poutahidis, "Cancer inflammation and regulatory T cells," *International Journal of Cancer*, vol. 127, no. 4, pp. 768–779, 2010.
- [16] M. Jovanovic, N. Gajovic, N. Zdravkovic et al., "Fecal galectin-3: a new promising biomarker for severity and progression of colorectal carcinoma," *Mediators of Inflammation*, vol. 2018, Article ID 8031328, 11 pages, 2018.
- [17] B. Khawar, M. H. Abbasi, and N. Sheikh, "A panoramic spectrum of complex interplay between the immune system and IL-32 during pathogenesis of various systemic infections and inflammation," *European Journal of Medical Research*, vol. 20, no. 1, p. 7, 2015.
- [18] P. Felaco, M. L. Castellani, M. A. De Lutiis et al., "IL-32: a newly-discovered proinflammatory cytokine," *Journal of Biological Regulators & Homeostatic Agents*, vol. 23, no. 3, pp. 141–147, 2009.
- [19] M. El-Far, P. Kouassi, M. Sylla, Y. Zhang, A. Fouda, T. Fabre et al., "Proinflammatory isoforms of IL-32 as novel and robust biomarkers for control failure in HIV-infected slow progressors," *Scientific Reports*, vol. 6, no. 1, article 22902, 2016.
- [20] G. Mabilleau and A. Sabokbar, "Interleukin-32 promotes osteoclast differentiation but not osteoclast activation," *PLoS One*, vol. 4, no. 1, article e4173, 2009.
- [21] M. Shioya, A. Nishida, Y. Yagi et al., "Epithelial overexpression of interleukin-32alpha in inflammatory bowel disease," *Clinical and Experimental Immunology*, vol. 149, no. 3, pp. 480–486, 2007.
- [22] M. Kudo, E. Ogawa, D. Kinose et al., "Oxidative stress induced interleukin-32 mRNA expression in human bronchial epithelial cells," *Respiratory Research*, vol. 13, no. 1, p. 19, 2012.
- [23] M. G. Netea, T. Azam, E. C. Lewis et al., "Mycobacterium tuberculosis induces interleukin-32 production through a caspase- 1/IL-18/interferon-γ-dependent mechanism," *PLoS Medicine*, vol. 3, no. 8, article e277, 2006.
- [24] E. H. Seo, J. Kang, K. H. Kim et al., "Detection of expressed IL-32 in human stomach cancer using ELISA and immunostaining," *Journal of Microbiology and Biotechnology*, vol. 18, no. 9, pp. 1606–1612, 2008.
- [25] L. A. B. Joosten, B. Heinhuis, M. G. Netea, and C. A. Dinarello, "Novel insights into the biology of interleukin-32," *Cellular* and Molecular Life Sciences, vol. 70, no. 20, pp. 3883–3892, 2013.
- [26] H.-M. Yun, J. H. Oh, J.-H. Shim et al., "Antitumor activity of IL-32β through the activation of lymphocytes, and the inactivation of NF-κB and STAT3 signals," *Cell Death & Disease*, vol. 4, no. 5, article e640, 2013.
- [27] S. R. Hamilton and L. A. Aaltonen, "Pathology and genetics: tumours of the digestive system," in *World Health Organization Classification of Tumours*, pp. 103–143, IARC, Lyon, France, 3rd edition, 2000.
- [28] G. Lanza, L. Messerini, R. Gafa, and M. Risio, "Colorectal tumors: the histology report," *Digestive and Liver Disease*, vol. 43, Supplement 4, pp. S344–S355, 2011.
- [29] S. B. Edge and C. C. Compton, "The American Joint Committee on Cancer: the 7th edition of the AJCC cancer staging manual and the future of TNM," *Annals of Surgical Oncology*, vol. 17, no. 6, pp. 1471–1474, 2010.

- [30] E. Lastraioli, L. Boni, M. R. Romoli et al., "VEGF-a clinical significance in gastric cancers: immunohistochemical analysis of a wide Italian cohort," *European Journal of Surgical Oncol*ogy, vol. 40, no. 10, pp. 1291–1298, 2014.
- [31] M. Raica, L. Mogoantă, A. M. Cîmpean et al., "Immunohistochemical expression of vascular endothelial growth factor (VEGF) in intestinal type gastric carcinoma," *Romanian Journal of Morphology and Embryology*, vol. 49, no. 1, pp. 37–42, 2008.
- [32] T. Iida, M. Iwahashi, M. Katsuda et al., "Tumor-infiltrating CD4+ Th17 cells produce IL-17 in tumor microenvironment and promote tumor progression in human gastric cancer," *Oncology Reports*, vol. 25, no. 5, pp. 1271–1277, 2011.
- [33] P. Lauren, "The two histological main types of gastric carcinoma: diffuse and so-called intestinal-type carcinoma. An attempt at a histo-clinical classification," *Acta Pathologica Microbiologica Scandinavica*, vol. 64, no. 1, pp. 31–49, 1965.
- [34] F. Petrelli, R. Berenato, L. Turati et al., "Prognostic value of diffuse versus intestinal histotype in patients with gastric cancer: a systematic review and meta-analysis," *Journal of Gastrointestinal Oncology*, vol. 8, no. 1, pp. 148–163, 2017.
- [35] M. Yaghoobi, R. Bijarchi, and S. A. Narod, "Family history and the risk of gastric cancer," *British Journal of Cancer*, vol. 102, no. 2, pp. 237–242, 2010.
- [36] P. Sipponen, M. Kekki, and M. Siurala, "Atrophic chronic gastritis and intestinal metaplasia in gastric carcinoma. Comparison with a representative population sample," *Cancer*, vol. 52, no. 6, pp. 1062–1068, 1983.
- [37] Y. Adachi, K. Yasuda, M. Inomata, K. Sato, N. Shiraishi, and S. Kitano, "Pathology and prognosis of gastric carcinoma: well versus poorly differentiated type," *Cancer*, vol. 89, no. 7, pp. 1418–1424, 2000.
- [38] J. Ma, H. Shen, L. Kapesa, and S. Zeng, "Lauren classification and individualized chemotherapy in gastric cancer," *Oncology Letters*, vol. 11, no. 5, pp. 2959–2964, 2016.
- [39] S. Ishigami, T. Arigami, Y. Uchikado et al., "IL-32 expression is an independent prognostic marker for gastric cancer," *Medical Oncology*, vol. 30, no. 2, p. 472, 2013.
- [40] C.-Y. Tsai, C.-S. Wang, M.-M. Tsai et al., "Interleukin-32 increases human gastric cancer cell invasion associated with tumor progression and metastasis," *Clinical Cancer Research*, vol. 20, no. 9, pp. 2276–2288, 2014.
- [41] P. Lertkiatmongkol, D. Liao, H. Mei, Y. Hu, and P. J. Newman, "Endothelial functions of platelet/endothelial cell adhesion molecule-1 (CD31)," *Current Opinion in Hematology*, vol. 23, no. 3, pp. 253–259, 2016.
- [42] J. R. Privratsky and P. J. Newman, "PECAM-1: regulator of endothelial junctional integrity," *Cell and Tissue Research*, vol. 355, no. 3, pp. 607–619, 2014.
- [43] Y. Kitadai, "Angiogenesis and lymphangiogenesis of gastric cancer," *Journal of Oncology*, vol. 2010, Article ID 468725, 8 pages, 2010.
- [44] B. Sennino, F. Kuhnert, S. P. Tabruyn et al., "Cellular source and amount of vascular endothelial growth factor and platelet-derived growth factor in tumors determine response to angiogenesis inhibitors," *Cancer Research*, vol. 69, no. 10, pp. 4527–4536, 2009.
- [45] N. Ferrara, K. Houck, L. Jakeman, and D. W. Leung, "Molecular and biological properties of the vascular endothelial growth

factor family of proteins," *Endocrine Reviews*, vol. 13, no. 1, pp. 18–32, 1992.

- [46] A. M. Duffy, D. J. Bouchier-Hayes, and J. H. Harmey, "Vascular endothelial growth factor (VEGF) and its role in nonendothelial cells: autocrine signalling by VEGF," in *Madame Curie Bioscience Database*, Landes Bioscience, Austin, TX, USA, 2013.
- [47] D. I. R. Holmes and I. Zachary, "The vascular endothelial growth factor (VEGF) family: angiogenic factors in health and disease," *Genome Biology*, vol. 6, no. 2, p. 209, 2005.
- [48] Y. Takahashi, Y. Kitadai, C. D. Bucana, K. R. Cleary, and L. M. Ellis, "Expression of vascular endothelial growth factor and its receptor, KDR, correlates with vascularity, metastasis, and proliferation of human colon cancer," *Cancer Research*, vol. 55, no. 18, pp. 3964–3968, 1995.
- [49] C. E. Sutton, L. A. Mielke, and K. H. G. Mills, "IL-17-producing γδ T cells and innate lymphoid cells," *European Journal of Immunology*, vol. 42, no. 9, pp. 2221–2231, 2012.
- [50] B. Pan, J. Shen, J. Cao et al., "Interleukin-17 promotes angiogenesis by stimulating VEGF production of cancer cells via the STAT3/GIV signaling pathway in non-small-cell lung cancer," *Scientific Reports*, vol. 5, no. 1, 2015.
- [51] M. Numasaki, J.-I. Fukushi, M. Ono et al., "Interleukin-17 promotes angiogenesis and tumor growth," *Blood*, vol. 101, no. 7, pp. 2620–2627, 2003.



The Scientific World Journal

Journal of Immunology Research



Research and Practice











BioMed Research International



Journal of Ophthalmology



Computational and Mathematical Methods in Medicine



International



Behavioural Neurology



Evidence-Based Complementary and Alternative Medicine







Research and Treatment





Oxidative Medicine and Cellular Longevity



Submit your manuscripts at www.hindawi.com